



**PATIENT PRESENTING CLINICAL SIGNS**

Monster McNair History: Pyrexia, inappetence.

**SPECIES** Physical Examination: N/A.

Feline Urinalysis: N/A.

CBC: Normal.

**BREED** Serum Biochemistry: N/A.

DSH Radiographic Findings: N/A.

**SEX**

MN

**Age**

8 years

**ULTRASONOGRAPHIC EXAMINATION OF THE ABDOMEN**

**Urinary System**

Full urinary bladder with a normal thickness and appearance of the wall. Small amount of floating hyperechoic sediment present. No uroliths evident.

**WEIGHT** Normal trigone area, proximal urethra (0.3 cm), and iliac blood vessels.

11 # Normal iliac lymph nodes. Ureters not visualized.

Normal renal size (left 3.8 cm, right 4.1 cm), echogenic appearance, cortico-medullary differentiation, pelvis, and capsule.

**INTERPRETED BY**

Remo Lobetti, BVSc,  
MMedVet (Med), PhD, Dipl.  
ECVIM

**Reproductive System**

N/A.

**IMAGING PERFORMED BY**

Sonya Myers, DVM

**Adrenal Glands**

Normal position, echogenic appearance, shape, and size. Left 0.42 cm, right 0.46 cm.

**HOSPITAL NAME**

Oviedo Veterinary Care and  
Emergency

**Spleen**

Normal size (0.7 cm) and echogenic appearance. Smooth homogenous parenchyma, regular curvilinear capsule, and normal vasculature. No evidence of inflammatory, neoplastic, infarction, or infiltrative changes noted.

**REFERRING VET**

Dr Cosgriff

**Liver**

Normal size, echogenic appearance, portal markings, and regular curvilinear capsule. No nodules or masses evident. Full gall bladder containing small amount of hyperechogenic sediment. Normal thickness and echogenic appearance of the gall bladder wall. Normal bile duct (0.3 cm).

**INVOICE**

303923

**Gastrointestinal**

**DATE**

2/22/23

Normal appearance of the duodenum, small intestine, ileo-cecal junction, and colon with no loss of layering, normal wall thickness (duodenum 0.21 cm, jejunum 0.18 cm, colon 0.2 cm) and peristalsis, and no distension of the lumen. Segmental thickening of the stomach at the pylorus (up to 0.85 cm) with no loss of layering or evidence of pyloric obstruction.



**PATIENT** *Pancreas*

Monster McNair

Normal size (right 0.7 cm) and echogenic appearance. Regular capsule. Normal echogenic appearance of the mesentery and fat surrounding the pancreas.

**SPECIES** *Free Abdomen*

Feline

Normal mesenteric lymph nodes (1.6 cm).  
No ascites evident.

**BREED**

DSH

**ULTRASONOGRAPHIC FINDINGS**

**SEX**

Primary Findings:

MN

- Gastric thickening.

**Age**

Secondary Findings:

8 years

- Gall and urinary bladder sediment.

**WEIGHT**

11 #

**INTERPRETATION OF THE FINDINGS & FURTHER RECOMMENDATIONS**

Etiologies for the stomach would be non-specific gastritis (dietary indiscretion, toxins, helminths), *Helicobacter* gastritis, inflammatory bowel disease, granulomatous gastritis, ulcerative gastritis, and emerging neoplasia.

**INTERPRETED BY**

Remo Lobetti, BVSc,  
MMedVet (Med), PhD, Dipl.  
ECVIM

Further assessment would be fecal analysis and gastroscopy with biopsies.

Specific therapy would be dependent on an etiological diagnosis.

**IMAGING PERFORMED BY**

Sonya Myers, DVM

**HOSPITAL NAME**

Oviedo Veterinary Care and  
Emergency

**REFERRING VET**

Dr Cosgriff

**INVOICE**

303923

**DATE**

2/22/23



**PATIENT**      **IMAGES**  
 Monster McNair      **Stomach**

**SPECIES**

Feline

**BREED**

DSH

**SEX**

MN

**Age**

8 years

**WEIGHT**

11 #

**INTERPRETED BY**

Remo Lobetti, BVSc,  
 MMedVet (Med), PhD, Dipl.  
 ECVIM

**IMAGING PERFORMED BY**

Sonya Myers, DVM

**HOSPITAL NAME**

Oviedo Veterinary Care and  
 Emergency

**REFERRING VET**

Dr Cosgriff



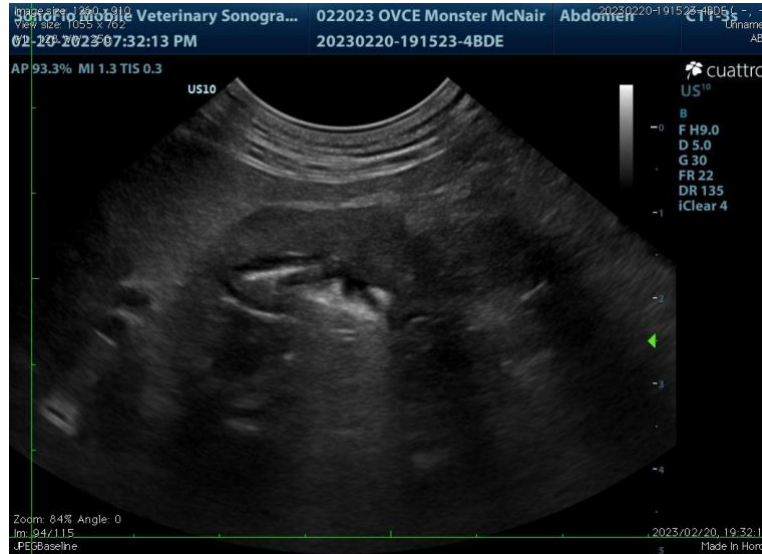

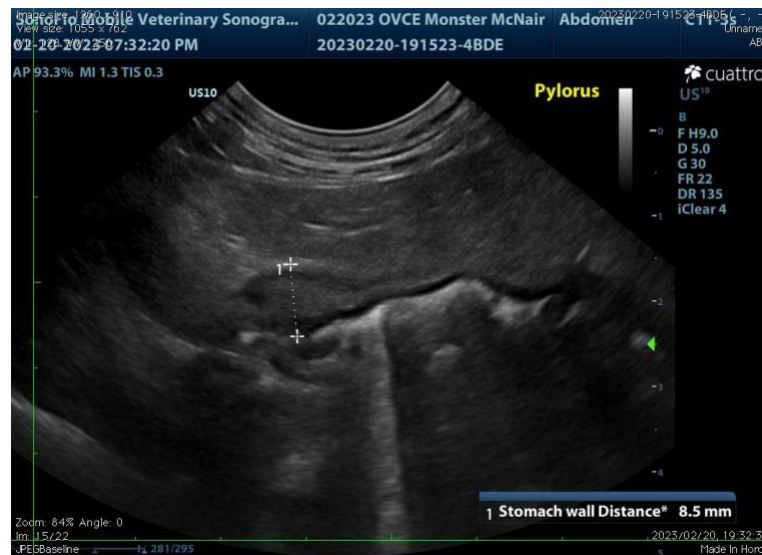

**INVOICE**

303923

**DATE**

2/22/23

The information and recommendations provided are based on the images presented by the referring veterinarian. No evaluation can be communicated regarding pathology that was not visible in the image/video clips provided.

Thank you for this referral. If the clinical or image interpretation does not parallel your findings or if I can be of any further assistance, please contact me.

**Remo Lobetti**, BVSc, MMedVet (Med), PhD, Dipl. ECVIM (Internal Medicine)  
[rlobetti@mweb.co.za](mailto:rlobetti@mweb.co.za)